1 / 3

Fig. 1

A**Normal prostatic epithelium**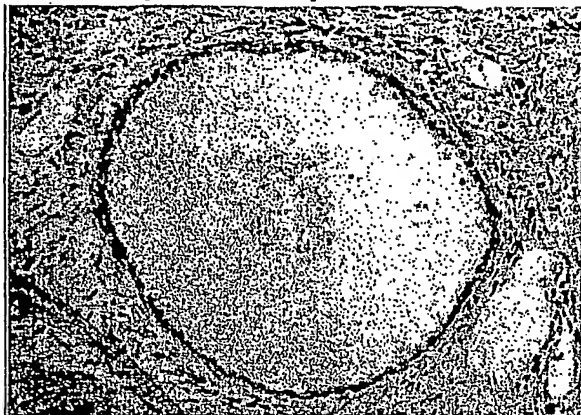 **prostatic intraepithelial neoplasia** **Prostate cancer**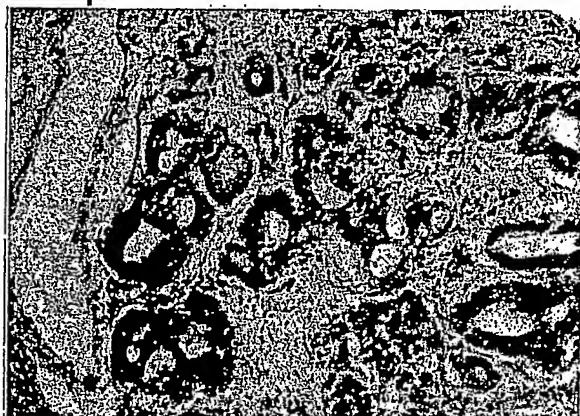 **B****pancreatic ductal adenocarcinoma** **normal pancreatic duct**

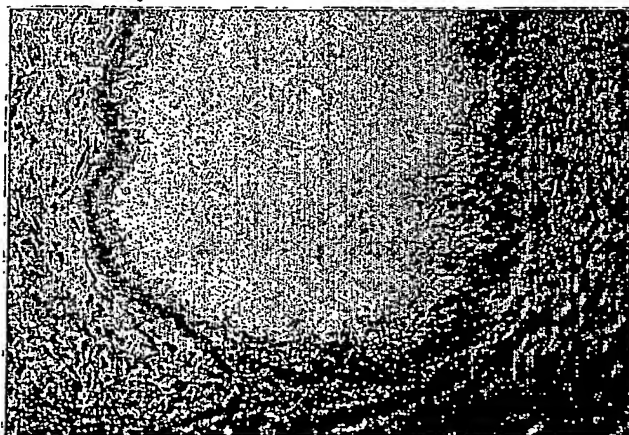

BEST AVAILABLE COPY

2 / 3

Fig. 2



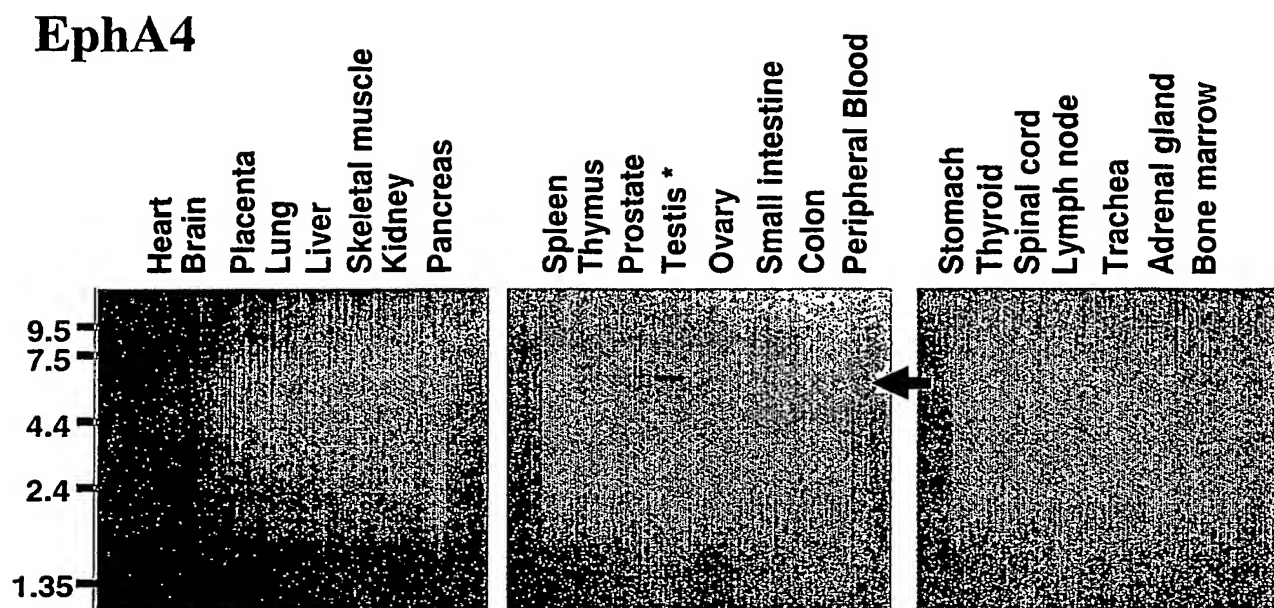

3 / 3

Fig. 3



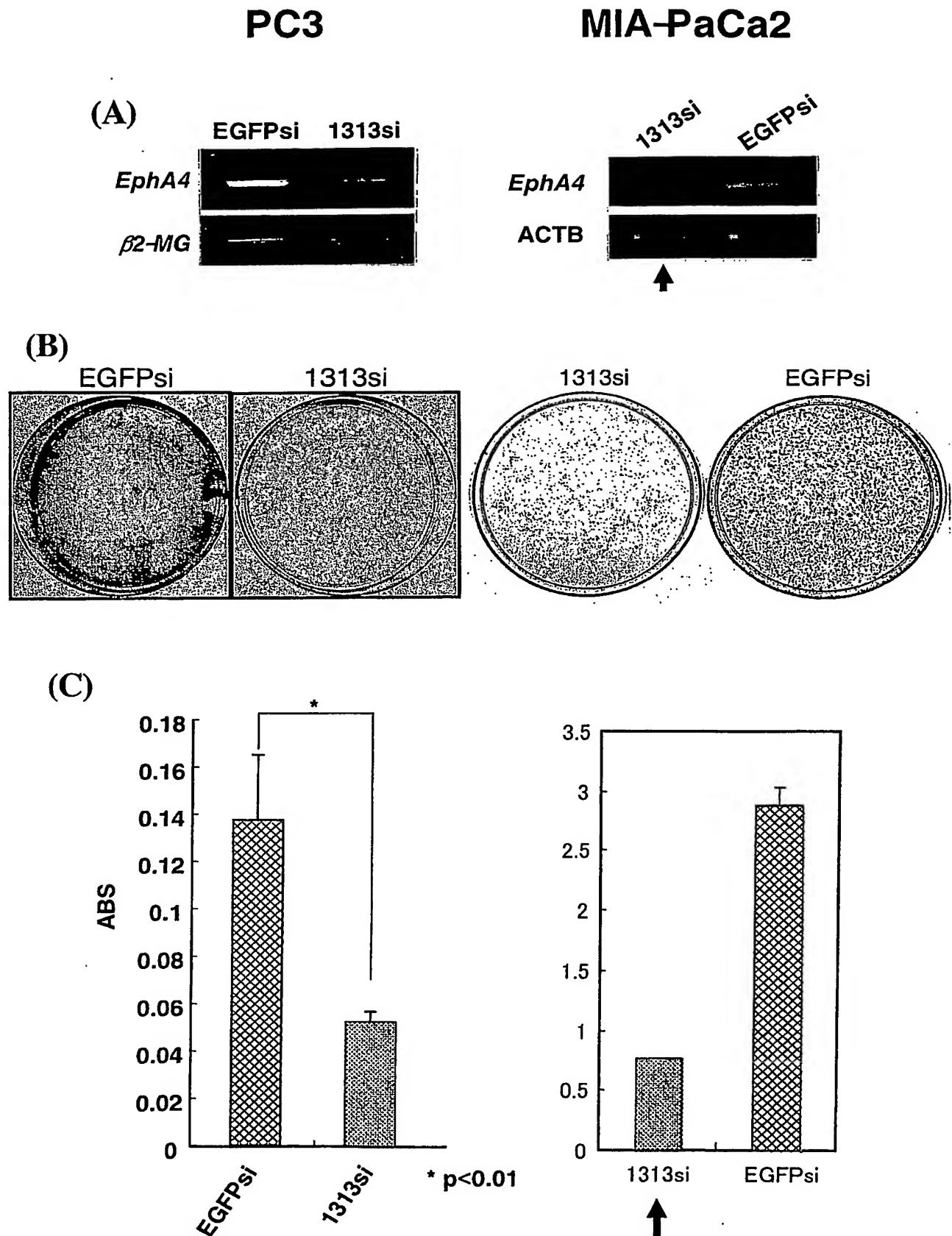

BEST AVAILABLE COPY